QUANTITATIVE ASSESSMENT OF BONE MICROARCHITECTURE IN THE HUMAN KNEE USING PHOTON-COUNTING CT IS FEASIBLE

Fahimeh Azari (1), Walter Coudyzer (2), Caroline E. Wyers (3,4,5), Joop P. van den Bergh (3,4), G. Harry van Lenthe (1)

1. KU Leuven, Leuven, Belgium; 2. University Hospital Leuven, Leuven, Belgium; 3. VieCuri Medical Center, Venlo, the Netherlands; 4. Maastricht University, Maastricht, the Netherlands; 5. Maastricht University Medical Centre, Maastricht, the Netherlands

Introduction

Visualization quantification and of bone microarchitecture are important in bone growth, aging, and disease studies. Bone microarchitecture can be noninvasively assessed using micro-computed tomography (µCT). While it is considered the gold standard for noninvasive imaging of bone, its applications have been limited due to its small field of view (FOV); more importantly, usage is limited to ex vivo analyses, hence, it cannot be used to evaluate bone and bone adaptive responses in a patient. High-resolution peripheral quantitative CT (HR-pQCT) is considered the gold standard for in vivo imaging of bone microstructure, but is limited in use because of the rather small FOV and a relatively long acquisition time [1]. Photon-counting CT (PCCT) is a promising alternative with a larger FOV and much shorter scanning time. It is unknown whether bone microstructure can be quantified using PCCT. Therefore, this study aimed to investigate the feasibility of using PCCT in quantifying bone microstructure and compare it to HR-pQCT.

Materials and methods

After obtaining ethical approval, one human cadaveric knee was scanned with PCCT (in-plane resolution: 0.14 mm; slice thickness: 0.10 mm), and HR-pQCT (0.06 mm voxel size). Anterior, central, and posterior volumes of interests (VOIs), each subdivided in three volumes of 2.5 mm height [2] (Figure 1) were defined in the load-

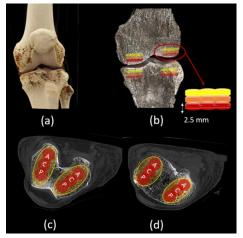

Figure 1: PCCT-based 3D rendering of the knee (a); location of the VOIs in the coronal view (b), in the femoral condyle (c), and in the tibial condyle (d).

bearing regions, resulting in 36 VOIs. Identical VOIs were mapped in PCCT and HR-pQCT images using image registration. Bone volume fraction (BV/TV), trabecular thickness (Tb.Th), trabecular separation (Tb.Sp), trabecular number (Tb.N), and structural model index (SMI) were quantified.

Results

BV/TV, Tb.Th, and Tb.Sp were highly correlated; correlations were lower for Tb.N and SMI (Table 1, Figure 2).

	r	р
BV/TV	0.84	< 0.001
Tb.Th	0.82	< 0.001
Tb.Sp	0.81	< 0.001
Tb.N	0.59	< 0.05
SMI	0.58	< 0.05

Table 1:	Correlation	between	PCCT-	and	HR-pQCT-
based par	rameters in 3	6 VOIs.			-

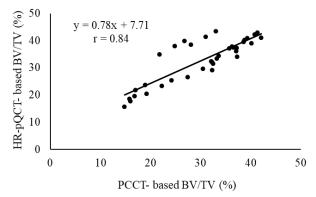

Figure 2: PCCT- and HR-pQCT- based BV/TV was highly correlated in 36 VOIs.

Conclusion

The good agreement between PCCT and HR-pQCT suggests that PCCT is a promising technique to visualize and quantify bone microstructure. The work will be extended to a larger number of knees. Moreover, μ CT will be used for further evaluation of PCCT.

References

- 1. Mys et al, JBMR 34:867-874, 2019.
- 2. Kroker et al, Bone 97:43-48, 2017.

